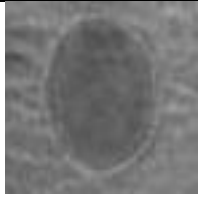
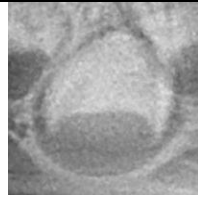
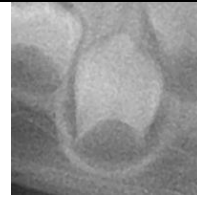



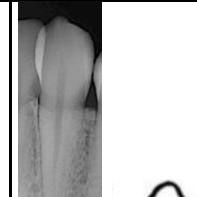









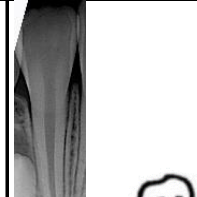






Canine Staging

O	C	D	E	F	G	H
						
						
Radiolucent crypt present	The crown is about 1/2 formed. The pulp chamber is evident and dentinal deposition is occurring.	Crown formation is complete to the DEJ.	Root length is less than the crown length.	Root length is at least as great as the crown length. Roots have funnel shaped endings.	Root walls are parallel but apices remain open.	Apical ends of the roots are completely closed. The peridontal membrane has a uniform width around the root.

Incisor Staging

O	C	D	E	F	G	H
						
						
Radiolucent crypt present	The crown is about 1/2 formed. The pulp chamber is evident and dentinal deposition is occurring.	Crown formation is complete to the DEJ.	Root length is less than the crown length.	Root length is at least as great as the crown length. Roots have funnel shaped endings.	Root walls are parallel but apices remain open.	Apical ends of the roots are completely closed. The peridontal membrane has a uniform width around the root.